

## 다발성 이시성 암: 5중복암 1예

성균관대학교 의과대학 강북삼성병원 내과<sup>1</sup>, 비뇨기과<sup>2</sup>, 이비인후과<sup>3</sup>, 외과<sup>4</sup>, 병리과<sup>5</sup>

이성윤<sup>1</sup> · 김병익<sup>1</sup> · 김홍주<sup>1</sup> · 주관중<sup>2</sup> · 이상혁<sup>3</sup> · 류창학<sup>4</sup> · 김동훈<sup>5</sup>

### Multiple Metachronous Malignancies: One Patient with Five Primary Malignancies

Sung Yun Lee<sup>1</sup>, Byung Ik Kim<sup>1</sup>, Hong Ju Kim<sup>1</sup>, Kwan Joong Joo<sup>2</sup>, Sang Hyuk Lee<sup>3</sup>, Chang Hak Yoo<sup>4</sup>, and Dong Hoon Kim<sup>5</sup>

*Departments of <sup>1</sup>Internal Medicine, <sup>2</sup>Urology, <sup>3</sup>Otorhinolaryngology-Head and Neck Surgery, <sup>4</sup>Surgery, <sup>5</sup>Pathology, Kangbuk Samsung Hospital, Sungkyunkwan University School of Medicine, Seoul, Korea*

We report a case of a 73-year-old male with multiple, metachronous primary malignancies. He presented with adenocarcinoma of the stomach with transverse colon invasion followed by bladder cancer, hypopharyngeal cancer, urothelial cancer, and hepatocellular carcinoma, in that order, over 10 years. While these multiples malignancies were separate entities, they shared several etiologic factors, including smoking. To the best of our knowledge, this is the first description of five metachronous malignancies in a Korean patient. (Korean J Med 2019;94:114-118)

**Keywords:** Multiple malignancies; Metachronous; Cigarette smoking; Five primary malignancies

### INTRODUCTION

Multiple primary malignancies (MPMs) are defined as those that are determined to be distinct entities and of non-metastatic origin [1]. They are classified as synchronous when they are identified within the first 6 months after the appearance of the first lesion, or as metachronous when they are identified thereafter [1,2]. MPMs have been diagnosed with increasing frequency during the past decade [3]. The overall prevalence of MPMs is 0.7-11.7% and it increases proportionally with age [1,4,5]. Several other factors are responsible for the development

of MPMs, including genetic predisposition and immune and environmental factors, such as chemicals, nutrition, viruses, chemotherapeutic regimens, and ionizing radiation [6,7]. Exposure to carcinogens can target different organs at the same time; for example, smoking can affect the lungs, nasopharynx, and bladder while human papilloma virus is associated with cancers of the vulva, vagina, and cervix [8]. In some cases, MPMs may arise by chance, as successful treatment of one malignancy prolongs survival, increasing the probability of the occurrence of a second malignancy. Some case reports have implicated a common trigger in the pathogenesis of MPMs [4,9-11], but the etiol-

Received: 2017. 10. 30

Revised: 2017. 12. 5

Accepted: 2017. 12. 7

Correspondence to Byung Ik Kim, M.D., Ph.D.

Department of Internal Medicine, Kangbuk Samsung Hospital, Sungkyunkwan University School of Medicine, 29 Saemunan-ro, Jongno-gu, Seoul 03181, Korea

Tel: +82-2-2001-2055, Fax: +82-2-2001-2797, E-mail: bik.kim@samsung.com

Copyright © 2019 The Korean Association of Internal Medicine

This is an Open Access article distributed under the terms of the Creative Commons Attribution Non-Commercial License (<http://creativecommons.org/licenses/by-nc/3.0/>) which permits unrestricted noncommercial use, distribution, and reproduction in any medium, provided the original work is properly cited.

ogy of MPMs is poorly understood. Here we report a case of a Korean patient with five primary malignant tumors that developed over an 11-year period and had a common trigger in their pathogenesis.

## CASE REPORT

The patient was a 73-year-old Korean male with a history of diabetes mellitus, hypertension and alcoholic liver cirrhosis. He had smoked 20 cigarettes/day for 40 years and drank heavily for 50 years. His family history was negative for malignancy. He presented with dyspnea on exertion during his first visit (2003). His blood pressure was 160/80 mmHg; his heart rate was 92 beats/min; his body temperature was 36.4°C, and his respiratory rate was 16 breaths/min.

His chest radiograph was normal. He had a hemoglobin level of 4.3 g/dL, white blood cell count of  $6.9 \times 10^9/L$ , platelet count

of  $178 \times 10^9/L$ , potassium level of 3.0 mmol/L, calcium level of 7.6 mg/dL, protein level of 5.6 g/dL, and albumin level of 3.0 g/dL. His blood sugar was normal, as was his liver and kidney function. Tumor marker levels were normal, except for carcinoembryonic antigen (CEA) (9.91 ng/mL). Serological testing was negative for HBsAg, HBsAb, and anti-HCV.

Esophagogastroduodenoscopy showed a huge ulcerofungating mass involving the antrum and lower body of the stomach, leading to obstruction of the pyloric ring (Fig. 1). The histological diagnosis was moderately differentiated adenocarcinoma of the stomach with transverse colon invasion. The patient underwent a subtotal gastrectomy with segmental resection of the colon.

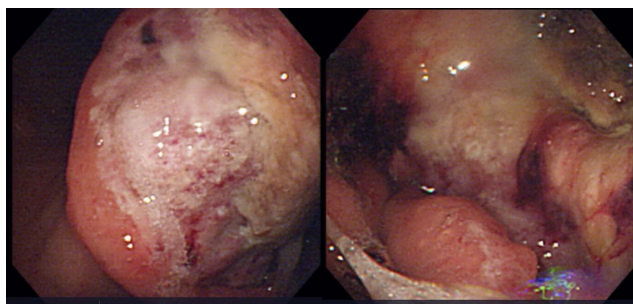

**Figure 1.** Esophagogastroduodenoscopic findings show a huge ulcerofungating mass involving the antrum and the lower body of the stomach, leading to obstruction of the pyloric ring.

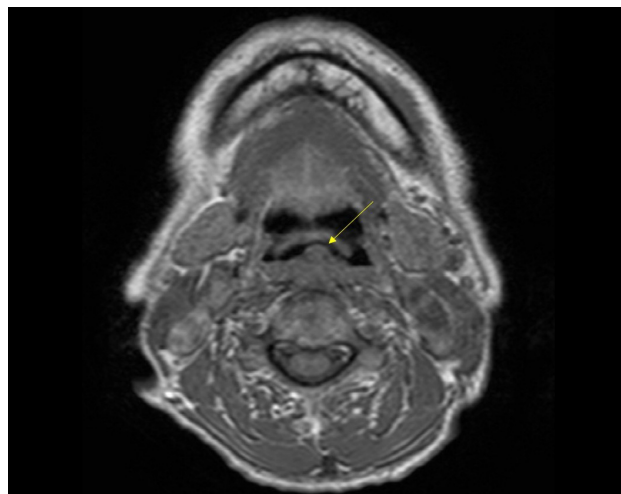

**Figure 3.** Neck magnetic resonance image shows a 1.3-cm soft-tissue mass in the retropharyngeal space at the level of the epiglottis. On the T1-weighted image, intense enhancement (arrow) was compatible with vascular structures.

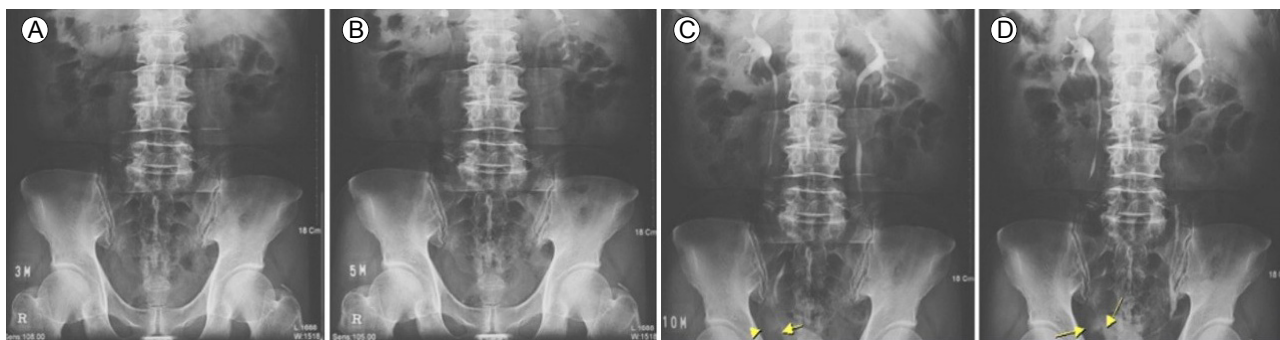

**Figure 2.** Intravenous pyelogram showing irregular intraluminal filling in the right lateral portion of the bladder (arrows and arrow-head), suggesting bladder cancer. (A) Nephrogram phase (3 minutes film). (B) Secretory phase (5 minutes film). (C) Pyelographic phase (10 minutes film). (D) Pyelographic phase (13 minutes film).

Two years later (2005), he developed gross hematuria, and an intravenous pyelogram showed irregular intraluminal filling of the bladder, suggesting bladder cancer (Fig. 2). Transitional cell carcinoma was diagnosed by pathology. He underwent transurethral resection of the bladder more than four times.

Five years later (2010), he presented with swallowing difficulty of more than 2 months' duration. Follow-up neck magnetic resonance imaging revealed a 1.3-cm soft-tissue mass in the retropharyngeal space at the level of the epiglottis (Fig. 3). The clinical diagnosis was hypopharyngeal squamous cell carcinoma. Partial pharyngectomy was performed followed by postoperative radiation therapy.

Three years later (2013), he developed dizziness and dyspnea.

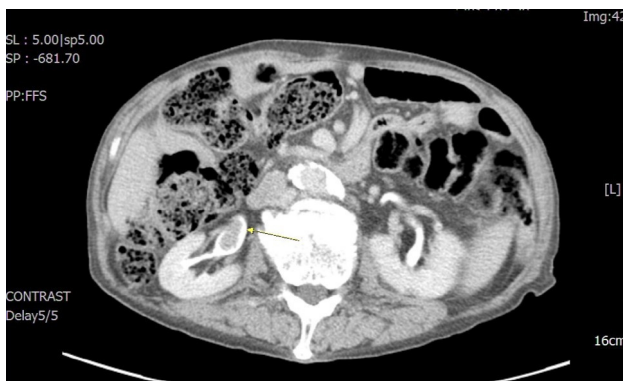

**Figure 4.** On enhanced abdominal computed tomography images, a 2.3-cm endoluminal mass (arrow) is seen in the right renal pelvis.

Computed tomography (CT) showed a 2.3-cm endoluminal mass in the right renal pelvis, suggesting urothelial cancer (Fig. 4). He underwent right nephroureterectomy.

The next year (2014), during regular follow-up, an abdominal ultrasound showed a 1.8-cm low-echoic lesion in the right lobe of the liver. CT of the liver showed an increased area (3.5 cm) of fat that contained a low-attenuating mass in hepatic segment V (Fig. 5). The tumor was histologically confirmed as hepatocellular carcinoma (HCC). After one session of radio-frequency ablation, a multidetector CT exam of the liver showed an enhancing soft-tissue lesion in the lower esophagus, later confirmed by pathology as squamous cell carcinoma with possible metastatic deposition in the gastrointestinal tract. The patient was treated only with palliative therapy.

In the 3 years since the diagnosis of five different primary cancers, the patient has been lost to follow up. The final diagnosis was multiple, metachronous primary malignancies, probably secondary to smoking.

## DISCUSSION

The following three criteria define MPMs: 1) Each tumor must be distinct from the others. 2) The tumors must present with definite features of malignancy. 3) The possibility that one tumor is a metastasis of another must be ruled out [12,13]. The prevalence of MPMs has increased, and in western countries

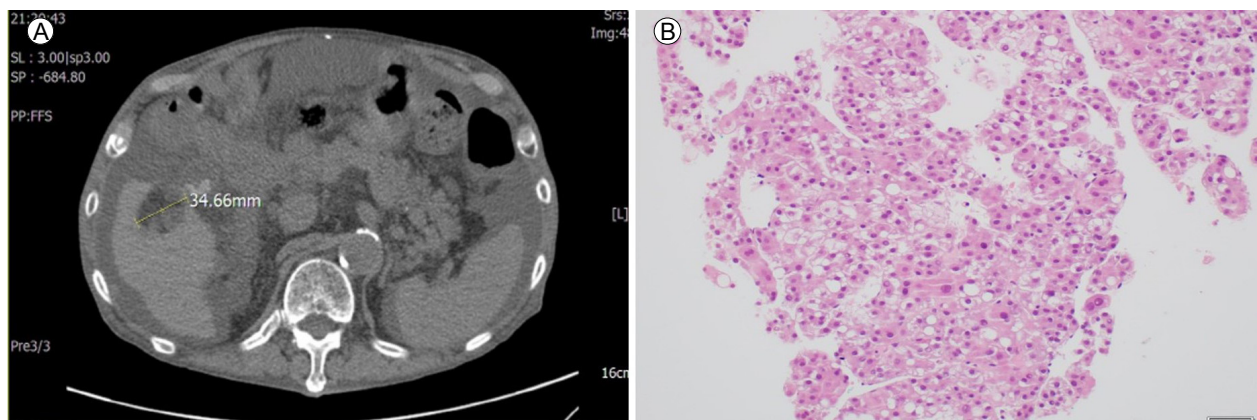

**Figure 5.** On non-enhanced liver computed tomography images, a 3.5-cm area of fat containing a low-attenuating mass is present in segment V of the liver (A). Histopathological study of the liver specimen shows poorly differentiated malignant cells, consistent with hepatocellular carcinoma (B) (H&E stain,  $\times 200$ ).

11.0-21.0% of all cancers involve more than one primary [14]. Case reports and studies with small sample sizes have investigated MPMs, including HCC [15,16]. In 2002, 11.5 % of all MPMs in Korea included liver cancer [17].

Several environmental factors, such as immunity, heredity, nutrition, and chemotherapeutic regimens, are thought to play a role in the development of primary and second malignancies [18]. In our patient, the multiple malignancies were confirmed to be separate entities, although they shared several etiologic factors, such as smoking. Our patient was a smoker, which is a well-documented risk factor not only for gastric, bladder, and urothelial cancer, but also for HCC. In the series of Kurishima et al. [18], 77.6% of the patients with multiple primary tumors were habitual smokers, including 68 patients (69.4%) with a 30 pack-year or more history of smoking. Fifty-seven (85.1%) of 67 patients with aerogastrointestinal and head and neck cancers were smokers. The development of a second primary is also a well-known consequence of chemotherapy [19,20], but our patient did not receive chemotherapy for any of the primary tumors.

It has been reported that a greater percentage of multiple primary cancers occur in the same organ or in organs of the same system than in unrelated organs [21]. The association between unrelated organs (stomach, bladder, pharynx, and liver) in our patient suggests the circulation of carcinogenic metabolites. Environmental and metabolic factors also played a role, including an unhealthy lifestyle, diabetes, and hypertension. The finding of Kurishima et al. [18], that most of the first primary tumors occurred in the gastrointestinal tract, was consistent with the pattern in our patient.

MPMs are challenging for both clinicians and patients because the treatment options are usually limited. A thorough clinical history is important to the management of MPMs, as it can explain the clinicopathological manifestations and identify the prognostic factors. Large-scale studies are therefore needed.

In conclusion, to the best of our knowledge, this is the first case report of five metachronous malignancies in a Korean patient. Despite the rarity of such cases, clinicians should be aware of the possibility of multiple malignancies during treatment of cancer patients. An aggressive follow-up should be per-

formed to determine the long-term survival of patients with MPMs.

**중심 단어:** 다발성 암; 이시성; 흡연; 다섯가지 원발성 암

## REFERENCES

1. Demandante CG, Troyer DA, Miles TP. Multiple primary malignant neoplasms: case report and a comprehensive review of the literature. *Am J Clin Oncol* 2003;26:79-83.
2. Luciani A, Balducci L. Multiple primary malignancies. *Semin Oncol* 2004;31:264-273.
3. Sakellakis M, Peroukides S, Iconomou G, Boumpoucheropoulos S, Kalofonos H. Multiple primary malignancies: a report of two cases. *Chin J Cancer Res* 2014;26:215-218.
4. Tabuchi T, Ito Y, Ioka A, Nakayama T, Miyashiro I, Tsukuma H. Tobacco smoking and the risk of subsequent primary cancer among cancer survivors: a retrospective cohort study. *Ann Oncol* 2013;24:2699-2704.
5. Hayat MJ, Howlader N, Reichman ME, Edwards BK. Cancer statistics, trends, and multiple primary cancer analyses from the Surveillance, Epidemiology, and End Results (SEER) Program. *Oncologist* 2007;12:20-37.
6. Gil Extremera B. Incidence of multiple primary malignancies. A retrospective study of ten years. *Rev Esp Oncol* 1980;27: 251-263.
7. Spratt JS Jr, Hoag MG. Incidence of multiple primary cancers per man-year of follow up: 20-year review from the Ellis Fischel State Cancer Hospital. *Ann Surg* 1966;164:775-784.
8. Fletcher H, Wharfe G, Williams E, Hanchard B, Mitchell D. Multiple metachronous malignancies, one patient with three primary malignancies: a case report. *J Med Case Rep* 2007; 1:15.
9. Petrucci MS, Bianconi F, Dolciami F, La Rosa F. Multiple primary cancers in women with gynaecological malignancies: a cancer registry-based study in Umbria region of Italy. *Eur J Gynaecol Oncol* 2014;35:631-634.
10. Shoni M, Parra-Herran CE, May T, Wright AA, Feltmate CM. Multiple synchronous primary gynecologic malignancies in an MSH2 mutation carrier with endometriosis. *J Clin Oncol* 2013;31:e33-e36.
11. Wang P, Zhang G, Shen H. Multiple synchronous primary malignancies induced by benzene exposure: a case report. *J Occup Med Toxicol* 2009;4:7.
12. Derwinger K, Gustavsson B. A study of aspects on gender and prognosis in synchronous colorectal cancer. *Clin Med Insights Oncol* 2011;5:259-264.
13. Aydiner A, Karadeniz A, Uygun K, et al. Multiple primary

- neoplasms at a single institution: differences between synchronous and metachronous neoplasms. *Am J Clin Oncol* 2000;23:364-370.
14. Liu Z, Liu C, Guo W, Li S, Bai O. Clinical analysis of 152 cases of multiple primary malignant tumors in 15,398 patients with malignant tumors. *PLoS One* 2015;10:e0125754.
  15. Wang Y, Wu XT. Stomach carcinoma presenting with a synchronous liver cancer: a case report and literature review. *Case Rep Gastrointest Med* 2014;2014:970293.
  16. Portolani N, Baiocchi G, Baronchelli C, Gheza F, Giulini SM. Multiple primary malignancies of the liver and the colon: a complex diagnostic and decisional process with a final unanswered question. *World J Surg Oncol* 2014;12:75.
  17. Lee JW, Kim JW, Kim NK. Clinical characteristics of colorectal cancer patients with a second primary cancer. *Ann Coloproctol* 2014;30:18-22.
  18. Kurishima K, Satoh H, Homma S, et al. Multiple primary malignancies in patients with lung cancer. *Radiol Oncol* 2005;39:49-53.
  19. Waller CF, Fetscher S, Lange W. Secondary chronic myelogenous leukemia after chemotherapy followed by adjuvant radiotherapy for small cell lung cancer. *Leuk Res* 1999;23:961-964.
  20. Johnson BE. Second lung cancers in patients after treatment for an initial lung cancer. *J Natl Cancer Inst* 1998;90:1335-1345.
  21. Watanabe S, Kodama T, Shimosato Y, et al. Multiple primary cancers in 5,456 autopsy cases in the National Cancer Center of Japan. *J Natl Cancer Inst* 1984;72:1021-1027.