

## ERRATUM

## 저칼슘혈증을 동반한 급성 화농성 갑상선염 1예

울산대학교 의과대학 강릉아산병원 내분비내과

유승진 · 심명숙 · 김원준 · 김은정 · 오광훈 · 이제훈 · 권준성

## A Case of Acute Suppurative Thyroiditis Complicated by Hypocalcemia

Seung Jin Yoo, Myoung Sook Shim, Won Jun Kim, Eun Jung Kim, Kwang Hoon Oh, Je Hoon Lee, and Jun Sung Kwon

*Division of Endocrinology, Department of Internal Medicine, Gangneung Asan Hospital, University of Ulsan  
College of Medicine, Gangneung, Korea*Korean J Med 2014;86(1):79-83. <http://dx.doi.org/10.3904/kjm.2014.86.1.79>.

다음과 같이 그림 5의 설명에 오류가 있어 수정합니다.



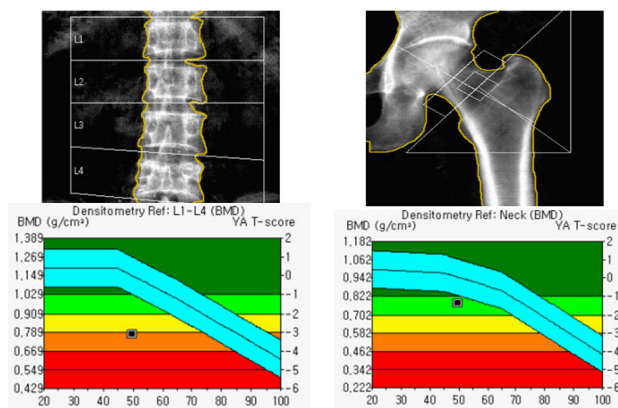

**Figure 5. Done** mineral density. Spine AP: T-score (-3.1); osteoporosis in the L-spine. Femur neck: T-score (-1.4); osteopenia in the femur neck.



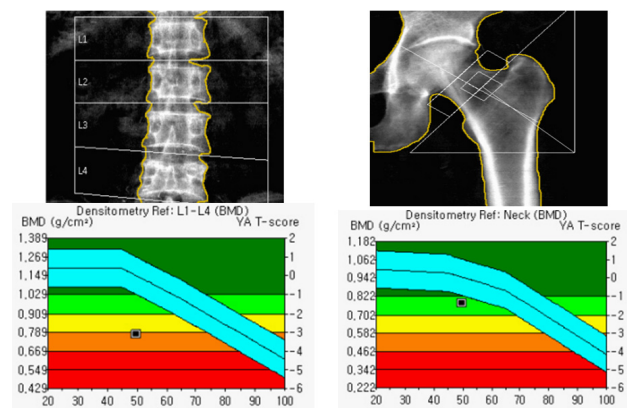

**Figure 5. Bone** mineral density. Spine AP: T-score (-3.1); osteoporosis in the L-spine. Femur neck: T-score (-1.4); osteopenia in the femur neck.