

췌장에서 발생한 고립성 섬유종: 증례보고 및 문헌조사

동아대학교 의과대학 ¹소화기내과학교실, ²병리학교실, ³영상의학교실

한승희¹ · 백양현¹ · 한상영¹ · 이성욱¹ · 정진숙² · 조진한³ · 권희진³

Solitary Fibrous Tumor of the Pancreas: A Case Report and Review of the Literature

Seung Hee Han¹, Yang Hyun Baek¹, Sang-young Han¹, Sung Wook Lee¹,
Jin Sook Jeong², Jin Han Cho³, and Hee-Jin Kwon³

¹*Devision of Gastroenterology, Department of Internal Medicine, Departments of ²Pathology and ³Radiology,*
Dong-A University College of Medicine, Busan, Korea

Solitary fibrous tumors (SFTs) are histologically characterized as mesenchymal tumors of probable fibroblastic origin that can arise at pleural and extrapleural sites. SFTs originating in the pancreas are extremely rare. Here, we report a case of pancreatic SFT in a 77-year-old female who presented with jaundice. A malignant neuroendocrine tumor (NET) was suspected based on radiologic findings. However, it is difficult to differentiate SFTs from a NET from radiographs and in this report, we summarize magnetic resonance imaging findings and discuss how to distinguish between SFT and NET using immunohistochemistry. Radical excision is the treatment of choice for SFT; however, in the present case, excision was not possible and close observation showed no changes 10 months after the diagnosis. (Korean J Med 2015;88:293-298)

Keywords: Pancreas; Solitary fibrous tumors

INTRODUCTION

Solitary fibrous tumors (SFTs) are found in pleural and extrapleural sites and histologically characterized as fibroblastic mesenchymal tumors. The pancreas is an extremely rare site of extrapleural SFT [1] and was first described in 1999 with only

13 cases reported to date [1-13]. Thus, there is a lack of awareness about the disease, which is difficult to diagnose. Here, we report a case of inoperable pancreatic SFT and review the diagnostic literature and discuss current treatment strategies.

Received: 2014. 5. 28

Revised: 2014. 8. 6

Accepted: 2014. 8. 20

Correspondence to Yang Hyun Baek, M.D., Ph.D.

Division of Gastroenterology, Department of Internal Medicine, Dong-A University College of Medicine, 32 Daesingongwon-ro, Seo-gu, Busan 602-714, Korea

Tel: +82-51-240-2728, Fax: +82-51-242-5852, E-mail: p100100@dau.ac.kr

Copyright © 2015 The Korean Association of Internal Medicine

This is an Open Access article distributed under the terms of the Creative Commons Attribution Non-Commercial License (<http://creativecommons.org/licenses/by-nc/3.0/>) which permits unrestricted noncommercial use, distribution, and reproduction in any medium, provided the original work is properly cited.

CASE REPORT

A 77-year-old female presented with a 1-month history of jaundice without other symptoms. Physical examination revealed icteric sclera and yellowish skin. The patient had undergone Roux-en-Y choledochojejunostomy and left hepatectomy with cholecystectomy for intrahepatic stones and common bile duct stones 20 and 13 years before this presentation, respectively. Abnormal laboratory findings included elevated bilirubin levels (total bilirubin = 13.1 mg/dL; direct bilirubin = 8.6 mg/dL) and the alkaline phosphatase level was 709 IU/L. Tumor marker levels, including carcinoembryonic antigen and carbohydrate antigen 19-9, were within the normal range. Abdominal ultrasonography showed a 1.4×1.5 -cm hypoechoic mass at the pancreatic head without stones. Computed tomography (CT) revealed a well-demarcated mass with enhanced contrast uptake in both

arterial and venous phases on the pancreatic head. The surrounding bile duct of the pancreaticoduodenal arcade was dilated. The mass was hypointense on T1-weighted magnetic resonance (MR) images and hyperintense on T2-weighted MR images (Fig. 1). Based on these imaging findings, a malignant neuroendocrine tumor (NET) was suspected. However, fluorodeoxyglucose-positron emission tomography (FDG-PET)/CT showed no significant FDG uptake in the mass.

Ultrasonography-guided needle biopsy of the pancreas was performed. Histologic evaluation showed a lesion composed of alternating hypercellular areas composed of spindle-shaped cells and hypocellular areas with hyalinized, keloid-like fibrous tissue. Hyalinized thick bands separated the alternating hypocellular and hypercellular areas. No cellular pleomorphism, mitosis, or necrosis was observed. These findings suggested a benign spindle cell proliferation such as SFT, inflammatory myofibroblastic

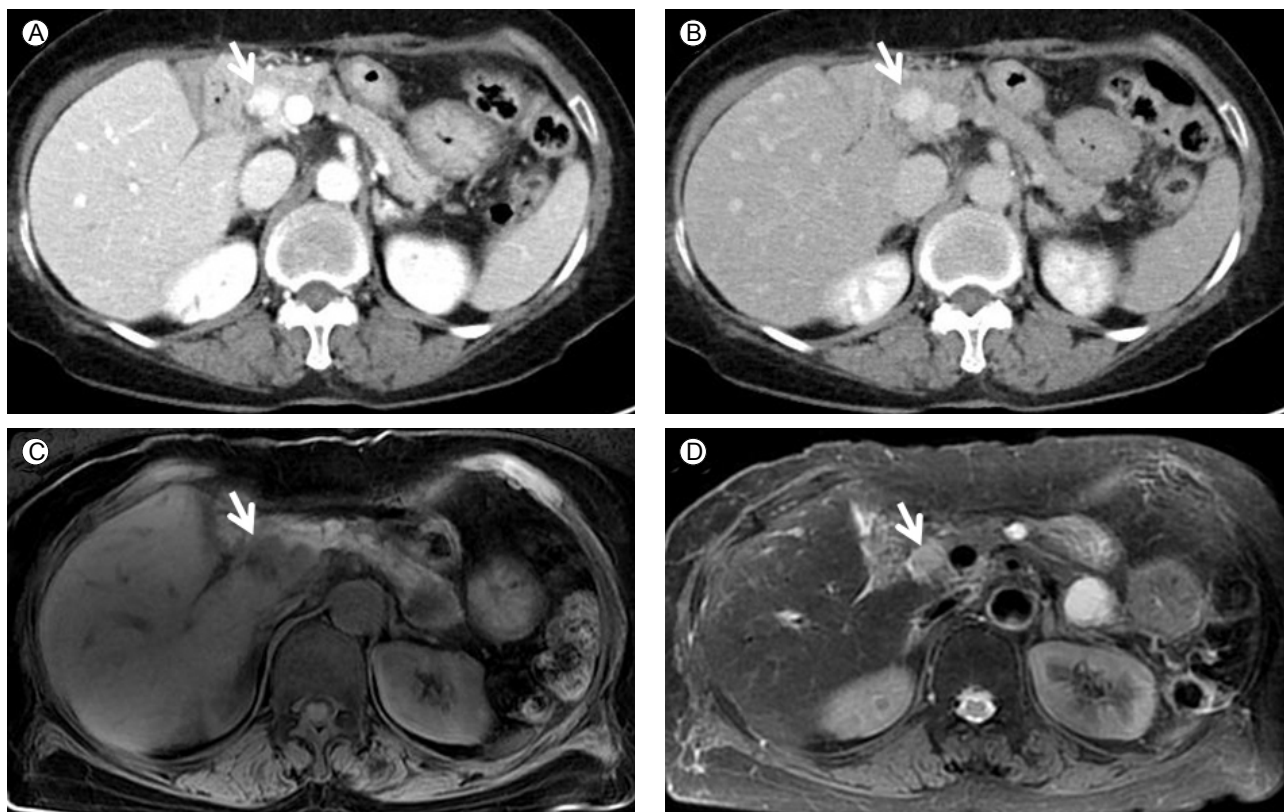

Figure 1. (A) CT scan reveals a well-demarcated mass with enhanced contrast uptake (white arrow) in arterial phase. (B) CT scan reveals a well-demarcated mass with mild enhanced contrast uptake (white arrow) in venous phase. (C) MR imaging shows a mass (white arrow) that is hypointense on T1-weighted MR images. (D) MR imaging shows a mass (white arrow) that is hyperintense on T2-weighted MR images. CT, computed tomography; MR, magnetic resonance.

tumor, or gastrointestinal stromal tumor (GIST). Immunohistochemistry revealed that CD34 and CD99 were strongly immunopositive, and c-kit and S100 were negative. The histologic and immunohistochemical findings were consistent with an SFT (Fig. 2). In the present case, radical excision was not possible because of the patient's surgical history. Follow-up ultrasonography showed no metastasis or changes in the size after 10 months (Fig. 3).

DISCUSSION

The 2002 World Health Organization classification defines SFT as a ubiquitous mesenchymal tumor of probable fibroblastic type with a prominent haemangiopericytoma-like branching vascular pattern. In 65% of SFT cases, the tumor arises from the pleura, but they can also be found at other sites [1,8], although the pancreas is an extremely rare extrapleural location [3,8]. Symptoms differ according to the location and size of the mass

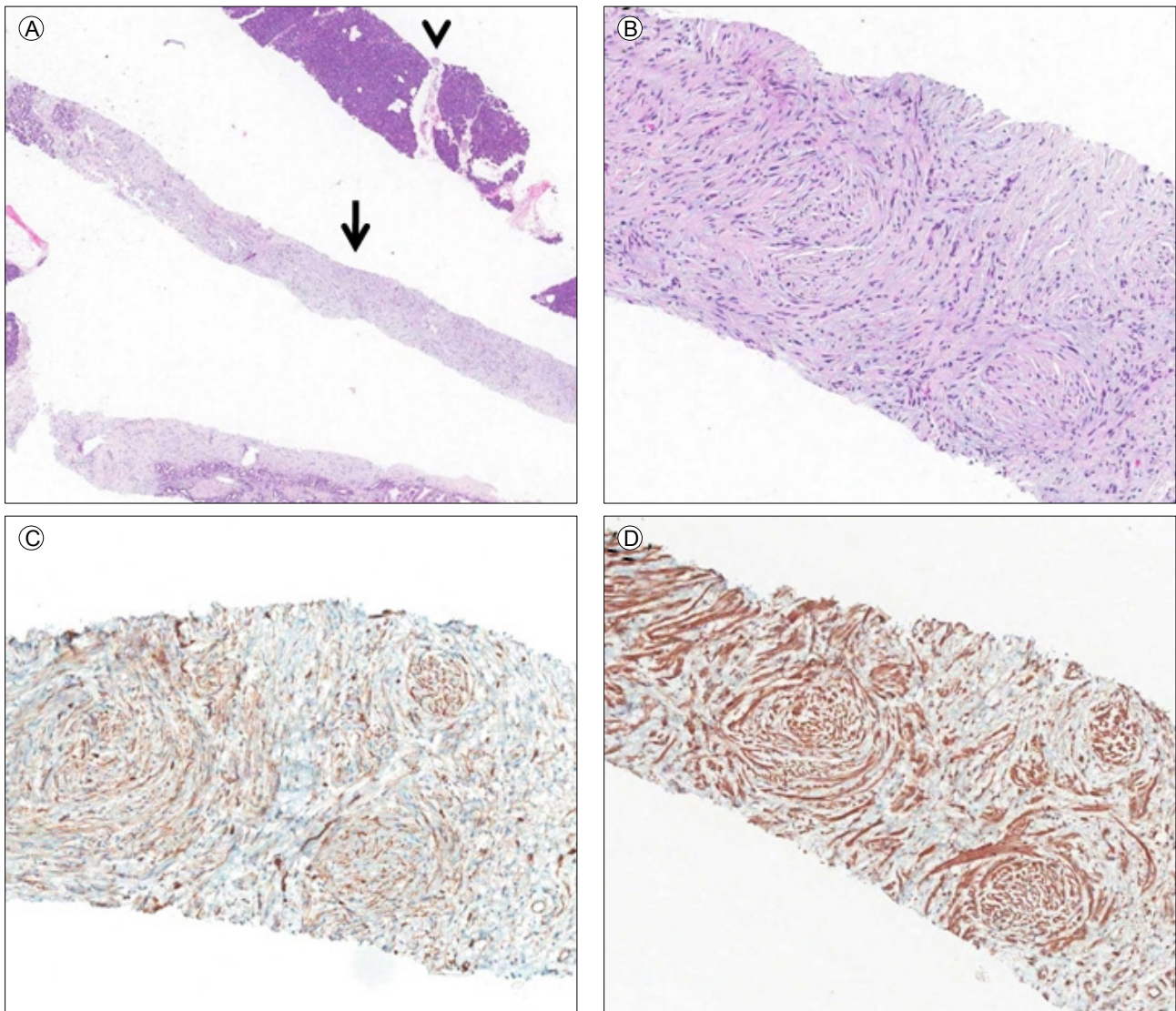

Figure 2. Histologic findings of pancreatic needle biopsy. (A) The pancreatic needle biopsy was suggestive of a pancreatic mass. The pancreas (arrow head) shows a lesion (arrow) composed of interlacing spindle cells (hematoxylin-eosin [H-E] stain, $\times 20$). (B) The lesion consisted of proliferating spindle cells arranged in an interlacing pattern (H-E stain, $\times 100$). (C) The spindle cells showed positive immunoreactivity against anti-CD34 antibodies ($\times 100$). (D) Immunoreactivity against anti-CD 99 antibodies was also positive ($\times 100$).

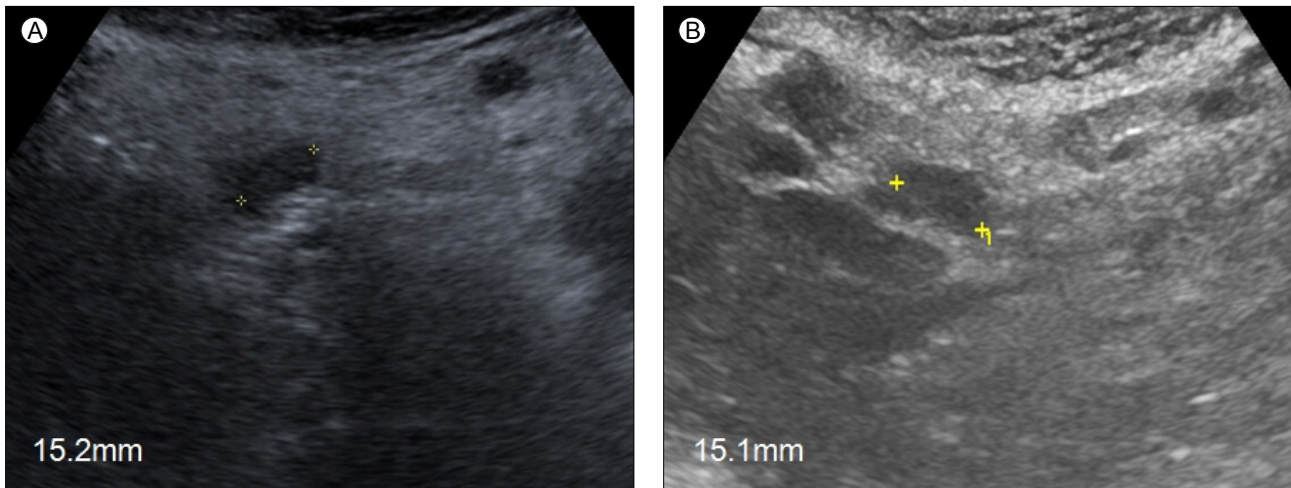

Figure 3. Abdominal ultrasonography. (A) Abdominal ultrasonography shows a 1.4×1.5 -cm hypoechoic mass at a pancreatic head without stones. (B) After 10 months, follow-up ultrasonography showed no changes in tumor size.

and include abdominal pain, constipation, jaundice, and weight loss. However, SFT is often asymptomatic because it is a benign neoplasm and slow-growing tumor [1]. In this case, the patient presented with jaundice.

On CT imaging, SFT generally shows a hypervascular, hyper-enhancing mass with contrast enhancement during both arterial and venous phases [1]. These features, which indicate a well-demarcated and well-enhanced lesion in both phases, are similar to those of NET. In contrast, MR imaging of SFT is controversial. Moreover, only pleural SFT, but not pancreatic SFT, has been detected by MR imaging. Tateishi et al. [14] analyzed the MR images of 22 patients with pleural SFT and showed that most pleural SFTs show low-intensity signal on both T1-weighted and T2-weighted images. However, MR findings of pancreatic SFTs have not been reported because this tumor is rare. Table 1 shows the MR findings of the present pancreatic SFT. Unlike pleural SFT, this pancreatic SFT showed low-intensity and high-intensity signals on T1-weighted and T2-weighted images (Table 1) [1-13]. High-intensity signal on T2-weighted images correspond to hemorrhage or cystic degeneration. Therefore, a pancreatic SFT showing high-intensity signal on T2-weighted images indicate high vascularity and cellularity. NET show similar signals on MR images. Therefore, SFT sometimes mimic NET [3-5,7,8]. Our radiologic findings initially suggested a NET, similar to those in other cases.

However, on FDG-PET/CT, SFT shows no significant FDG uptake, whereas malignant NET is usually characterized by FDG uptake. Immunohistochemistry is useful for differentiating SFT [1]. Pathology findings show proliferating spindle cells in SFT, whereas NET is defined as epithelial neoplasms. Other differential diagnoses of SFTs include several tumors such as GIST, schwannoma, and fibromyxoid sarcoma. Histologically, SFT is characterized by alternating hypocellular and hypercellular areas separated by thick bands. Immunohistochemically, SFT expresses CD34 in 80-90% of cases and CD99 in 70% of cases. They are usually negative for c-kit, S100 protein, desmin, and cytokeratins, which are markers of GIST, schwannoma, and fibromyxoid sarcoma, respectively. CD34 immunoreactivity is also found in GIST, although SFT and GIST differ in the expression of other markers such as c-kit, which is expressed only in GIST. Therefore, in the present study, CD34 and c-kit expression was assessed in the diagnosis of SFT.

Radical excision is the treatment of choice for SFT [1,6-9]. Approximately 10-15% of SFTs are malignant. The criteria for SFT malignancy include large tumor size (> 50 mm), disseminated disease at presentation, infiltrative margins, and histologic features consistent with high cellularity, nuclear pleomorphism, areas of tumor necrosis, and an increased mitotic index (> 4 mitoses/10 high-powered fields). Malignant SFTs have reduced CD34 immunoreactivity. However, in the present case, radical ex-

Table 1. Clinical and radiological characteristics of pancreatic solitary fibrous tumors

No.	Author	Sex /age	Site	Size (cm)	Radiology	Arterial CT	Venous CT	MRI T1	MRI T2
1	Adachi [2] 1999	M/66	Body	5.5	Recurrence gastric cancer	Enhanced	Enhanced	Hypointensity	Hyperintensity
2	Lüttges [3] 1999	F/50	Body	5.5	Endocrine tumor	Enhanced	Enhanced	Not performed	Not performed
3	Chatti [4] 2006	M/41	Body	13.0	Endocrine tumor	Enhanced	Enhanced	Hypointensity	Hyperintensity
4	Miyamoto [5] 2007	F/41	Head-body	2.0	Endocrine tumor	Enhanced	Enhanced	Not performed	Not performed
5	Gardini [6] 2007	F/62	Head	3.0	Not available	Enhanced	Enhanced	Not performed	Not performed
6	Srinivasan [7] 2008	F/78	Body	5.0	Endocrine tumor	Hyper-enhanced	Enhanced	Not performed	Not performed
7	Kwon [8] 2008	M/54	Body	4.5	Endocrine tumor or SPEN	Enhanced	Enhanced	Hypointensity	Hyperintensity
8	Chetty [1] 2009	F/67	Body	2.6	Endocrine tumor	Enhanced	Enhanced	Not performed	Not performed
9	Ishiwatari [9] 2009	F/58	Head	3.0	Endocrine tumor	Enhanced	Enhanced	Hypointensity 1	Hyperintensity
10	Sugawara [10] 2010	F/55	Head	7.0	Not available	Enhanced	Enhanced	Hypointensity	Heterogeneous Hyperintensity
11	Tasdemir [11] 2012	F/24	Head	18.5	Not available	Enhanced	Enhanced	Not performed	Not performed
12	Chen [12] 2013	F/49	Head	13.0	Endocrine tumor	Enhanced	Enhanced	Not performed	Not performed
13	Hwang [13] 2014	F/53	Head	5.2	SPEN	Enhanced	Enhanced	Hypointensity	Hyperintensity
14	Current case	F/77	Head	1.5	Endocrine tumor	Enhanced	Enhanced	Hypointensity	Hyperintensity

CT, computed tomography; MRI, magnetic resonance imaging; M, male; F, female; SPEN, solid pseudopapillary epithelial neoplasm.

cision was not possible and the patient was treated by close follow-up; the lesion showed no changes.

In conclusion, we report a rare case of pancreatic SFT. Radiologic imaging such as CT and MR may aid the diagnosis of pancreatic SFT. However, other types of tumor should be excluded, including NET, and microscopic and immunohistochemical studies are necessary for accurate diagnosis. In addition, all pancreatic SFT has been removed surgically, whereas the present case was followed-up by close observation with no interval change or atypia after 10 months. We recommend clinical follow-up for SFT treatment if the criteria of malignancy are not met.

중심 단어: 췌장, 고립성 섬유종

REFERENCES

1. Chetty R, Jain R, Serra S. Solitary fibrous tumor of the pancreas. *Ann Diagn Pathol* 2009;13:339-343.
2. Adachi T, Sugiyama Y, Saji S. Solitary fibrous benign mesothelioma of the peritoneum: report of a case. *Surg Today* 1999;29:915-918.
3. Lüttges J, Mentzel T, Hübner G, Klöppel G. Solitary fibrous tumour of the pancreas: a new member of the small group of mesenchymal pancreatic tumours. *Virchows Arch* 1999;435: 37-42.
4. Chatti K, Nouira K, Ben Reguigua M, et al. Solitary fibrous tumor of the pancreas. A case report. *Gastroenterol Clin Biol* 2006;30:317-319.
5. Miyamoto H, Molena DA, Schoeniger LO, Haodong Xu. Solitary fibrous tumor of the pancreas: a case report. *Int J Surg Pathol* 2007;15:311-314.
6. Gardini A, Dubini A, Saragoni L, Padovani F, Garcea D. Benign solitary fibrous tumor of the pancreas: a rare location of extra-pleural fibrous tumor. Single case report and review of the literature. *Pathologica* 2007;99:15-18.
7. Srinivasan VD, Wayne JD, Rao MS, Zynger DL. Solitary fibrous tumor of the pancreas: case report with cytologic and surgical pathology correlation and review of the literature. *JOP* 2008;9:526-530.
8. Kwon HJ, Byun JH, Kang J, Park SH, Lee MG. Solitary fibrous tumor of the pancreas: imaging findings. *Korean J Radiol* 2008;9 Suppl:S48-S51.
9. Ishiwatari H, Hayashi T, Yoshida M, et al. A case of solitary fibrous tumor of the pancreas. *Nihon Shokakibyo Gakkai Zasshi* 2009;106:1078-1085.
10. Sugawara Y, Sakai S, Aono S, et al. Solitary fibrous tumor of the pancreas. *Jpn J Radiol* 2010;28:479-482.
11. Tasdemir A, Soyuer I, Yurci A, Karahanli I, Akyildiz H. A huge solitary fibrous tumor localized in the pancreas: a young women. *JOP* 2012;13:304-307.
12. Chen JW, Lü T, Liu HB, et al. A solitary fibrous tumor in the pancreas. *Chin Med J (Engl)* 2013;126:1388-1389.
13. Hwang JD, Kim JW, Chang JC. Imaging findings of a solitary fibrous tumor in pancreas: a case report. *J Korean Soc Radiol* 2014;70:53-57.
14. Tateishi U, Nishihara H, Morikawa T, Miyasaka K. Solitary fibrous tumor of the pleura: MR appearance and enhancement pattern. *J Comput Assist Tomogr* 2002;26:174-179.